Respuestas

Tipos de tejido conectivo



Denso irregular



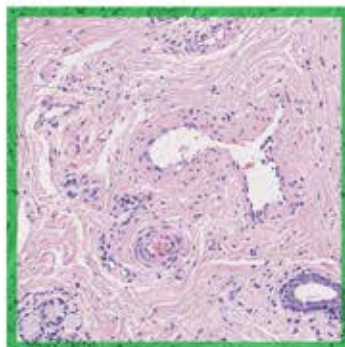

Denso regular



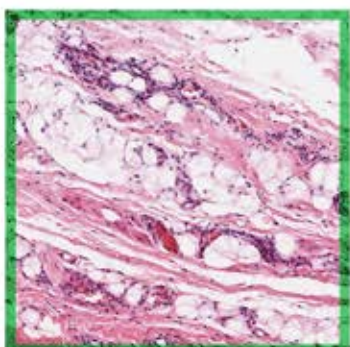

Laxo



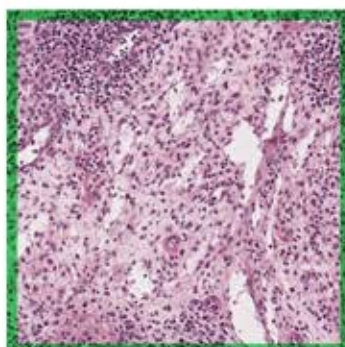

Reticular



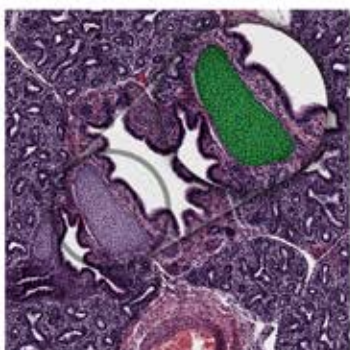

Cartílago hialino



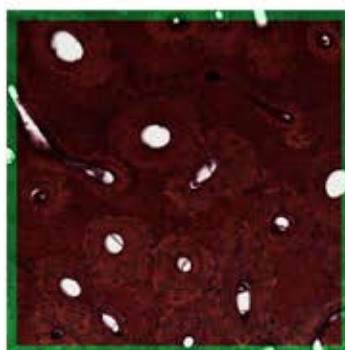

Hueso



Sangre



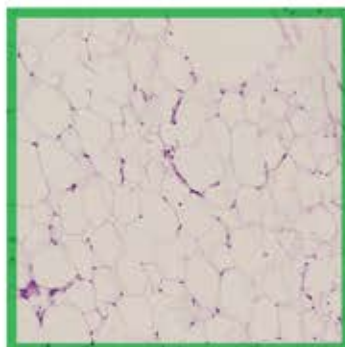

Tejido adiposo